Veterinary Research Forum. 2014; 5 (2) 157 - 160

Journal Homepage: vrf.iranjournals.ir

Hemangiopericytoma in a young dog: Evaluation of histopathological and immunohistochemical features

Fatemeh Namazi¹, Mohammad Abbaszadeh Hasiri^{2*}, Ahmad Oryan¹, Ali Moshiri²

¹ Department of Pathobiology, School of Veterinary Medicine, Shiraz University, Shiraz, Iran; ² Department of Clinical Studies, School of Veterinary Medicine, Shiraz University, Shiraz, Iran.

Article Info	Abstract
Article history:	In the present study, we describe a subcutaneous mass between the left flank and hip in a 2-
Designed Of October 2012	year-old male Great Dane dog. Histopathologically, cells appeared to be spindle shaped around
Received: 06 October 2012	a central capillary together with a fingerprint pattern. Immunohistochemical analysis presented
Accepted: 02 March 2013	that the neoplastic cells expressed vimentin, but did not stain for S-100 protein. On the basis of
Available online: 15 June 2014	histopathology and immunohistochemical findings, the present tumor was diagnosed as canine
	hemangiopericytoma. Hemangiopericytoma could be considered in differential diagnosis list of
Key words:	any mass in the skin (even in young dogs) and must be identified histopathologically.
P	
Dog	
Hemangiopericytoma	
Histopathology	
Immunohistochemistry	© 2014 Urmia University. All rights reserved.
	© 2014 Official Offic

همانژیوپری سیتوما در یک قلاده سگ جوان: ارزیابی هیستوپاتولوژی و چهره ایمونوهیستوشیمی

چکیدہ

در این مطالعه، یک توده زیر جلدی در ناحیه تهیگاه چپ در یک قلاده سگ ۲ ساله نر نژاد گریت دین مورد بررسی قرار می گیرد. در مقاطع هیستوپاتولوژی، سلولهای دوکی شکل در یک الگوی ضرب انگشتی پیرامون یک مویرگ مرکزی قرار داشتند. در بررسی ایمونوهیستوشیمیایی، سلولهای توموری از لحاظ وایمنتین مثبت و از لحاظ 100-S منفی بودند، لذا با توجه به یافتههای هیستوپاتولوژی و ایمونوهیستوشیمیایی تومور همانژیوپریسیتوما تشخیص داده شد. بنابراین تومور همانژیوپریسیتوما می تواند در لیست تشخیص تفریقی توده های پوستی حتی در سگ م گرفته و می بایست به روش هیستوپاتولوژی تشخیص داده شد.

واژه های کلیدی: ایمونوهیستوشیمی، سگ، همانژیوپریسیتوما، هیستوپاتولوژی

*Correspondence:

Mohammad Abbaszadeh Hasiri. DVM, DVSc

Department of Clinical Studies, School of Veterinary Medicine, Shiraz University, Shiraz, Iran.

E-mail: abbaszadeh@shirazu.ac.ir

Introduction

Hemangiopericytoma was first described in human by Stout et al. and recognized in dogs 4 years later.^{1,2} This neoplasm is a spindle cell tumor, arising in subcutis, which is common in dogs and rare in cats. The neoplastic cells surround capillaries and post-capillary venules. This mesenchymal neoplasm derives from vascular pericytic contractile cells around vessels.^{3,4} In humans, hemangiopericytomas are often malignant and can involve many structures such as central nervous system, viscera, and somatic soft tissues.⁵ Most of these tumors develop in deep soft tissues.⁶ However, canine hemangiopericytomas are almost often found in subcutaneous layer of integument of the extremities and are classified as malignant connective tissue tumors.7 Recently, the epitheloid, storiform and perivascular forms have been described as morphological subtypes of hemangiopericytoma.⁸ It has been shown that epithelioid form is the most common and aggressive subtype.9

Hemangiopericytomas are typically diagnosed on middle-aged or older dogs (average age is 7 to 10 years). The large breeds of dogs appear over-represented, but there is no significant sex predilection.^{4,10} The best recommended treatment for hemangiopericytoma is to surgical removal of the mass with wide margins. If the total lump and a substantial healthy rim surrounding the neoplastic mass are removed, re-occurrence of the growth is unlikely, and it has been stated that approximately 70% of these neoplasms can be controlled by surgical excision.³ When the tumor recurs, it becomes more aggressive;^{11,12} however, they rarely metastasize in dogs.¹³ Histopathological analysis together with classification of subtypes, quantification of cell proliferation and apoptosis rates have been reported helpful to determine prognosis of this tumor.⁹

Case Description

A 2-year-old male Great Dane dog was evaluated for a cutaneous mass. This mass was located between the left flank and hip, raised in subcutis and it was approximately 5 cm in diameter. The skin over the neoplasm was alopecic and ulcerated (Fig. 1). Complete blood count, thoracic radiographs and popliteal lymph node size were normal. The mass was removed by excisional biopsy. The sample was fixed in 10% neutral buffered formalin and sections of the tumor were stained with hematoxylin and eosin (H&E) for histopathological evaluation. In addition, an immunohistological analysis was performed to differentiate the tumor from peripheral nerve sheath tumor and confirm the histopathological diagnosis. Immunohistochemical expression of vimentin and S-100 protein were used in formalin-fixed, paraffin-embedded sample and sections of 5-µm in thickness were processed with avidin-biotinperoxidase complex (ABC) technique. Mayer's hematoxylin was used for counter staining.

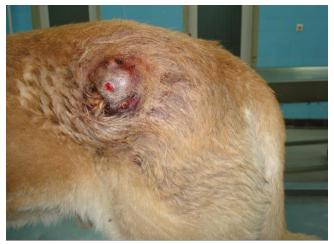

Fig. 1. Gross appearance of the subcutaneous mass. The skin over the neoplasm was alopecic and ulcerated.

Results

Grossly, the mass was a solitary, circumscribed, greyish-white and demonstrated a firm consistency. Histopathological features revealed a hypercellular pattern similar a fingerprint. On a higher magnification, the individual cells appeared to be multiple layers of spindle shaped around a central capillary, forming whorls, together with collagenous stroma. The predominant cells had eosinophilic cytoplasm with prominent nuclei. The mitotic figures were scarce (Fig. 2a).

By application immunohistochemical staining, the tumor cells expressed vimentin, but did not stain for S-100 protein (Figs. 2b and 2c). On the basis of the histopathological and immunohistochemical findings, the tumor was diagnosed a subcutaneous canine hemangiopericytoma. Recurrence or other masses on the skin were not seen in 6 month follow up.

Discussion

Some neoplasms have exclusive histopathological features and can be distinguished from other tumors by pathological analyses. On histopathological evaluation of the present case, a fingerprint pattern around a central capillary was seen as the hallmark of hemangiopericytoma and consequently the perivascular subtype of hemangiopericytoma was diagnosed. Because occasional cases of soft tissue tumors may present the fingerprint pattern, differential diagnosis of these tumors without immunohistochemical analyses is often impossible, so various techniques such as immunohistochemical and ultrastructural studies have been used to diagnose and evaluate hemangiopericytomas.7,14 In addition, recent studies indicate that hemangiopericytomas have been over-diagnosed in both humans and dogs, as the diagnostic term "hemangiopericytoma" is often used to denote the histologic pattern

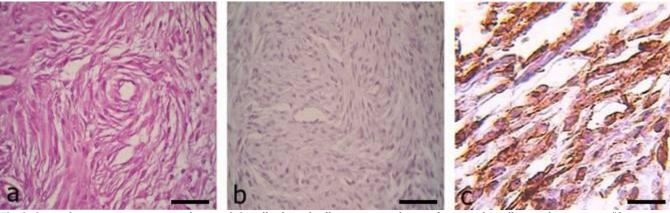

Fig. 2. Canine hemangiopericytoma, subcutis. **a)** Spindle shaped cells are arranged around a central capillary, a characteristic "fingerprint pattern" appearance, in the collagenous stroma is seen. H & E. Bar =56 μ m; **b)** As it is expected immunolabelling with S-100 is negative for this canine hemangiopericytoma. Bar =56 μ m; **c)** Neoplastic cells are positive by immunolabelling with vimentin. Bar =56 μ m.

created by a variety of spindle cell tumors with a whorling pattern, rather than a specific tumor of pericytes.^{13,15,16} The ABC staining technique has been used for evaluation of nuclear and cytoplasmic activation in hemangiopericytoma. Hemangiopericytomas may appear histologically similar to peripheral nerve sheath tumors including schwannomas and neurofibromas, fibrosarcoma or synovial sarcoma and thus they should be differentiated from each other. In contrast to hemangiopericytoma, whorls in peripheral nerve sheath tumor are less noticeable, and most of them surround sclerotic collagen rather than capillaries. In addition, focal spindle cell areas are rarely observed in the sections of hemangiopericytoma, but these cells are never arranged in long bundles or fascicles as in fibrosarcoma or synovial sarcoma.¹⁷ S-100 protein is a valuable immuno-

References

- 1. Stout AP, Murray M, Gabbiani R. Hemangiopericytoma: A vascular tumor featuring Zimmerman's pericytes. Ann Surg 1942; 116: 26-33.
- Pulley LT, Stannard AA. Tumors of the skin and soft tissue. In: Pulley LT, Stannard AA, Moulton JE (Eds.). Tumors in domestic animals. 3rd ed. Berkeley, USA: University of California Press 1990; 48-51.
- 3. Mazzei M, Milanta F, Citi S, et al. Hemangiopericytoma: Histological spectrum, immunohistochemical characterization and prognosis. Vet Dermatol 2002; 13(1): 15-21.
- 4. Meuten DJ. Tumors in domestic animals. 4th ed. Iowa, USA: Iowa State press 2002; 94.
- Madewell BR, Griffey SM, Munn RJ. Ultrastructure of canine vasoformative tumors. J Vasc Res 1992; 29(2): 50-55.
- Miyauchi A, Fukase M, Tsutsumi M, et al. Hemangiopericytoma-induced osteomalacia: Tumor transplantation in nude mice causes hypophosphatemia and tumor extracts inhibit renal 25-hydroxyvitamin D1-hydroxylase activity. J Clin Endocrinol Metab 1988; 67(1): 46-53.

histochemical marker for identification of neural differentiation¹⁸ which peripheral nerve sheath tumors are generally positive for vimentin and S-100¹⁹. In the present study, the lack of staining for S-100 protein for hemangiopericytoma distinguishes it from peripheral nerve sheath tumor and supports a former diagnosis of canine hemangiopericytoma. Negative immunohistochemical stain for S-100 protein has also been found in human hemangiopericytomas.^{20,21}

Hemangiopericytoma could be considered in differential diagnosis list of any mass in the skin especially on limbs. Although this tumor has been reported more in aged dogs, our case showed it could happen on young dogs too. Any subcutaneous mass, in any age, must be identified histopathologically and insuspicion of tumor removed completely.

- 7. Nappi O, Ritter JH, Pettinato G, et al. Hemangiopericytoma: Histological pattern or clinical entity? Semin Diagn Pathol 1995; 12(3): 221-232.
- Goldschmidt MH, Henderick MJ. Tumors of the skin and soft tissue. In: Meuten DJ. (Eds.). Tumors of domestic animals. 4th ed. Iowa, USA: Iowa State Press 2002; 45-117.
- Santos SV, Torres LN, da Silva TC, et al. Canine hemangiopericytoma: Cell proliferation and apoptosis in the perivascular, storiform and epithelioid histological subtypes and their significance for prognosis. Braz J Vet Pathol 2009; 2(1): 23-28.
- 10. Graves GM, Bjorlin DE, Mahaffey E. Canine hemangiopericytoma: 23 cases (1967–1984). J Am Vet Med Assoc 1988; 192(1): 99-102.
- 11. Richardson RC, Render JA, Rudd RG, et al. Metastatic canine hemangiopericytoma. J Am Vet Med Assoc 1983; 182(7): 705-706.
- Goldschmidt MH, Shofer OFS. Canine hemangiopericytoma. In: Gold-Schmidt MH, Shofer OFS. (Eds.). Skin tumors of the dog and cat. Oxford, UK: Pergamon Press 1992; 168-174.

- 13. Perez J, Bautista MJ, Rollon E, et al. Immunohistochemical characterization of hemangiopericytomas and other spindle cell tumors in the dog. Vet Pathol 1996; 33(4): 391-397.
- 14. Schurch W, Skalli O, Lagace R, et al. Intermediate filament proteins and actin isoforms as markers for soft tissue tumor differentiation and origin. Hemangiopericytomas and glomus tumors. Am J Pathol 1990; 136(4): 771-786.
- Weiss SW, Goldblum JR. Enzinger and Weiss's soft tissue tumors. 4th ed. St. Louis, USA: Mosby 2001; 1001-1021.
- 16. Williamson MM, Middleton DJ. Cutaneous soft tissue tumors in dogs: Classification, differentiation, and histogenesis. Vet Dermatol 1998; 9(1): 43-48.
- 17. Enzinger FM, Weiss SW. Soft tissue tumors. 3rd ed. St. Louis, USA: Mosby 1995; 713-733.

- Handharyani E, Ochiai K, Kadosawa T, et al. Canine hemangiopericytoma: An evaluation of metastatic potential. J Vet Diagn Invest 1999; 11(5): 474-478.
- 19. Chijiwa K, Uchida K, Tateyama S. Immunohistochemical evaluation of canine peripheral nerve sheath tumors and other soft tissue sarcomas. Vet Pathol 2004; 41(4): 307-318.
- 20. Nielsen GP, Dickersin GR, Provenzal JM, et al. Lipomatous hemangiopericytoma: A histologic, ultrastructural and immunohistochemical study of a unique variant of hemangiopericytoma. Am J Surg Pathol 1995; 19(7): 748-756.
- 21. Nakagawa T, Shinoda Y, Masuko Y, et al. Hemangiopericytoma of the sigmoid mesentery: Report of a case with immunohistochemical findings. Surg Today 1997; 27(1): 64-67.